Anatomy 338 Lab 6 The Brain
Sebastian Lechuga

Directional Terms		Meninges	
Rostral/Caudal		Dura mater	
Dorsal/Ventral		Dural reflections	
		Falx cerebri	
		Tentorium cerebelli	
		Arachnoid mater	
		Arachnoid granulations	
		Pia mater	
Cerebrum		Ventricles	
Cerebral hemispheres		Lateral Ventricle	
Sulci		Anterior horn of lateral ventricle	
Gyri		Body of lateral ventricles	
		Inferior horn of lateral ventricle	
Cerebral cortex		Posterior horn of lateral ventricle	

Corpus callosum Median longitudinal fissure Central sulcus Frontal lobe Precentral gyrus Parietal lobe Postcentral gyrus Temporal lobe Superior temporal gyrus Middle temporal gyrus Inferior temporal gyrus Hippocampus Amygdala Occipital lobe Calcarine sulcus Lateral (Sylvian) Fissure Parieto-occipital sulcus Insula		Interventricular foramen (of Monro) Third ventricle Interthalamic adhesion Cerebral aqueduct Fourth ventricle Cerebellum Brainstem Midbrain Pons Medulla oblongata Blood Supply to the Brain Vertebral arteries Internal carotid arteries	
---	--	--	--

Thalamus		Anterior cerebral arteries	
Hypothalamus		Middle cerebral arteries	
Basal ganglia		Posterior cerebral arteries	
Caudate nucleus		Anterior communicating artery	
Putamen		Posterior communicating artery	
Globus pallidus			
Internal capsule			
Anterior commissure			



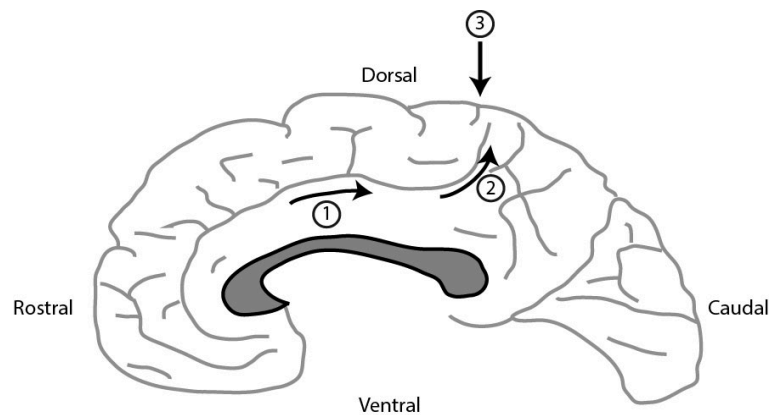

Lateral ventricle

Anterior horn

Interventricular foramen

Third ventricle

Cerebral aqueduct

Fourth ventricle

Central canal

Posterior horn

Inferior horn

Median aperture

Lateral aperture





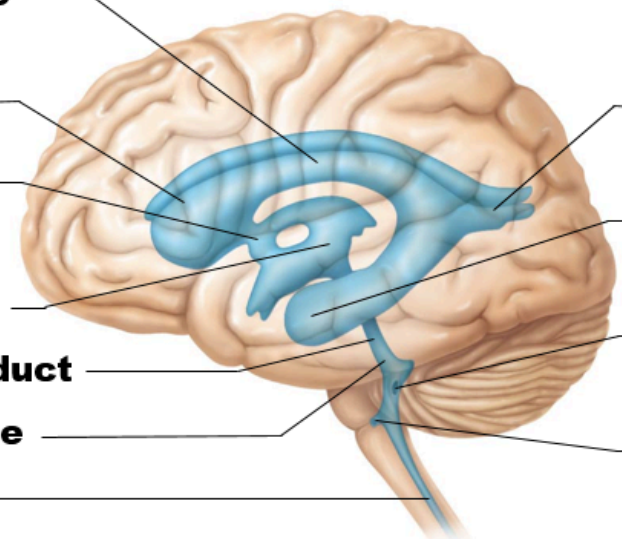

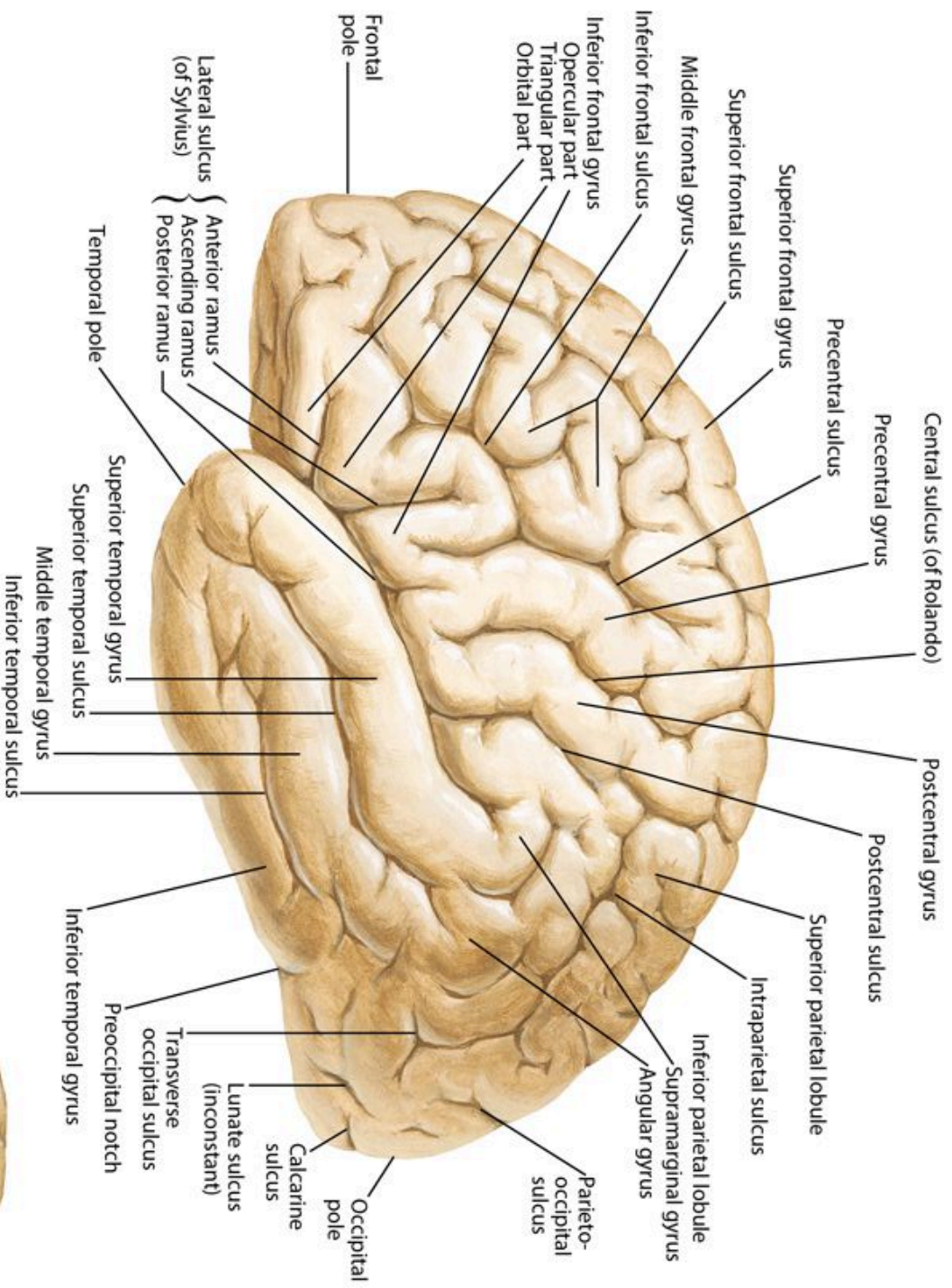

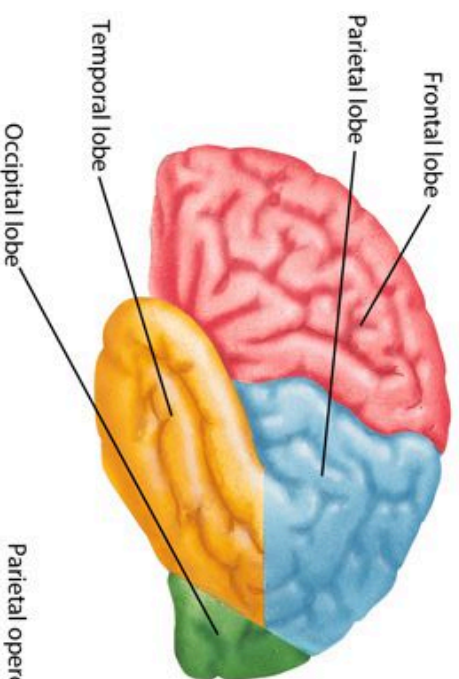

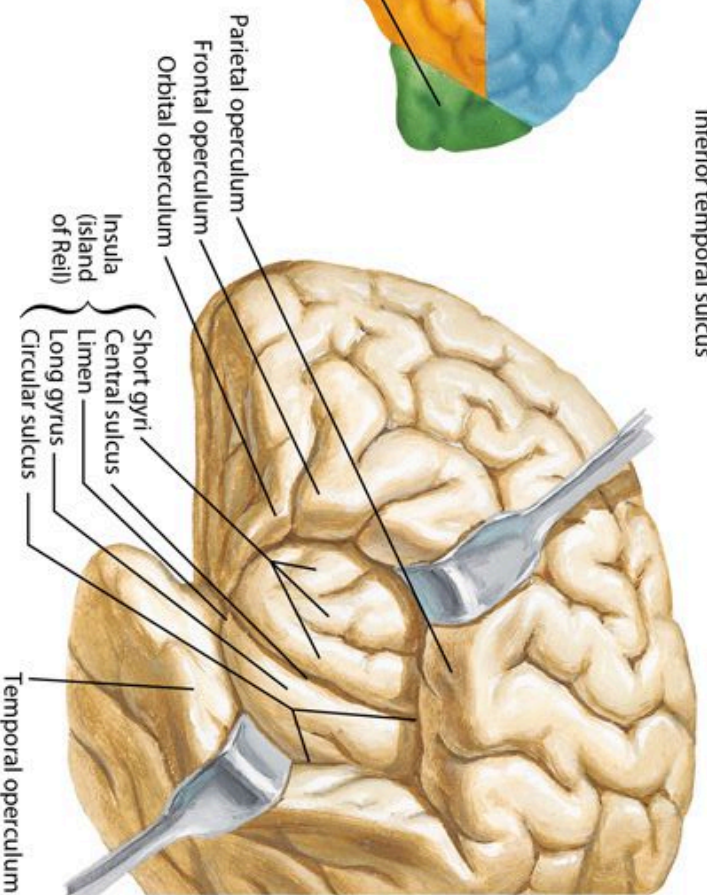

J. Netter M.D.

Blood Supply to the Brain

